



APAMT MENATOX





CLINICAL CASE:

A male found lying by a small road is rushed to the hospital. Upon admission, he is in a coma and hyperventilating, showing no other abnormal clinical features. Despite supportive care, he dies the next day. The following day, three more patients are admitted: one in a coma and two with gastric upset and chest pain, blaming food from a wedding two days prior. One patient reports visual disturbances, and all are hyperventilating. They receive supportive care but deteriorate within hours. Meanwhile, a nearby health center reports two dozen patients from the same area being admitted, some in severe condition.



SUBJECTS & PRESENTERS

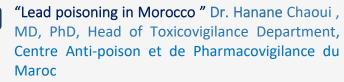



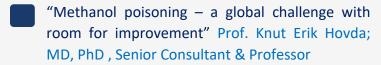









7th OCTOBER 2024

EST 03:00 (New York), CET 08:00 (Rabat), CEST 09:00 (Oslo), SAST 10:00 (Johannesburg), IRST 11:30 (Tehran), IST 13:30 (Mumbai), AEST 18:00 (Melbourne), NZST 20:00 (Auckland)

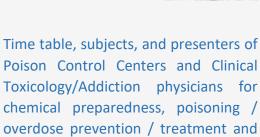





Direct Link

https://otago.zoom.us/meeting/register/tJYpdeyvqz kjGdVDnJK4qKyh7NBRJacs-a1p#/registration

For more details Official website

contactapamt@gmail.com

toxicological outbreaks in Asia- Pacific,

www.apamt.org

Middle East, Africa and Europe